

DOFAA 21 april extreme platvoeten



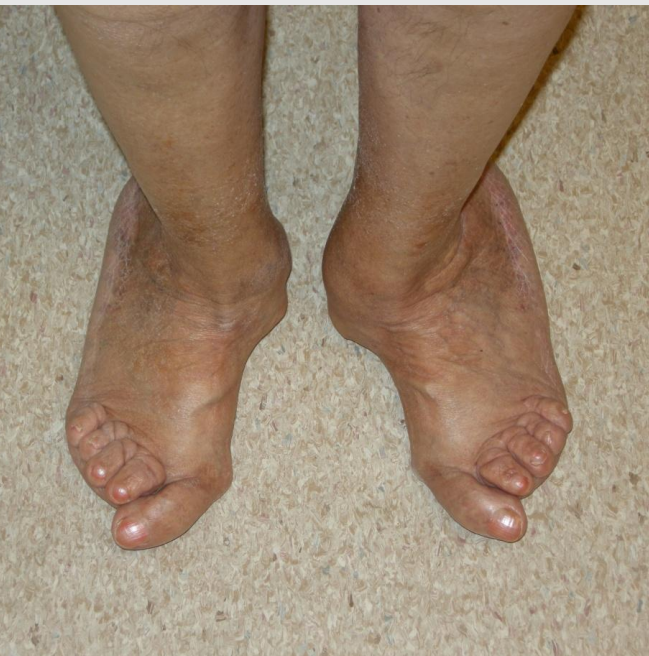

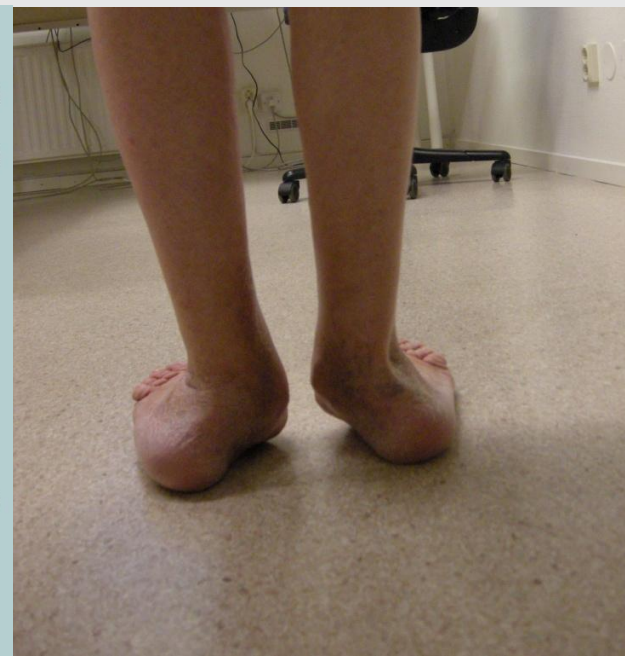

2003 & 2005

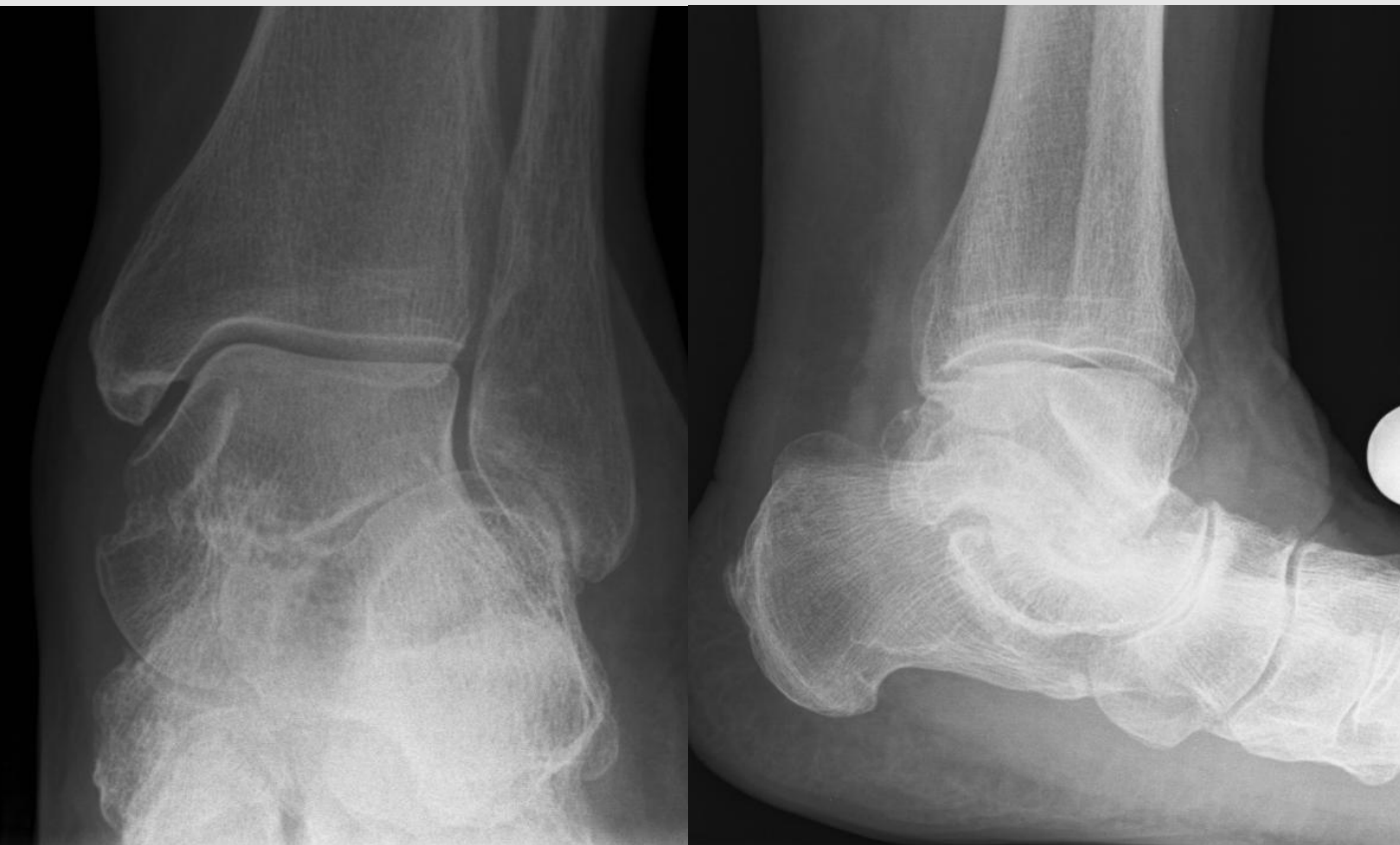

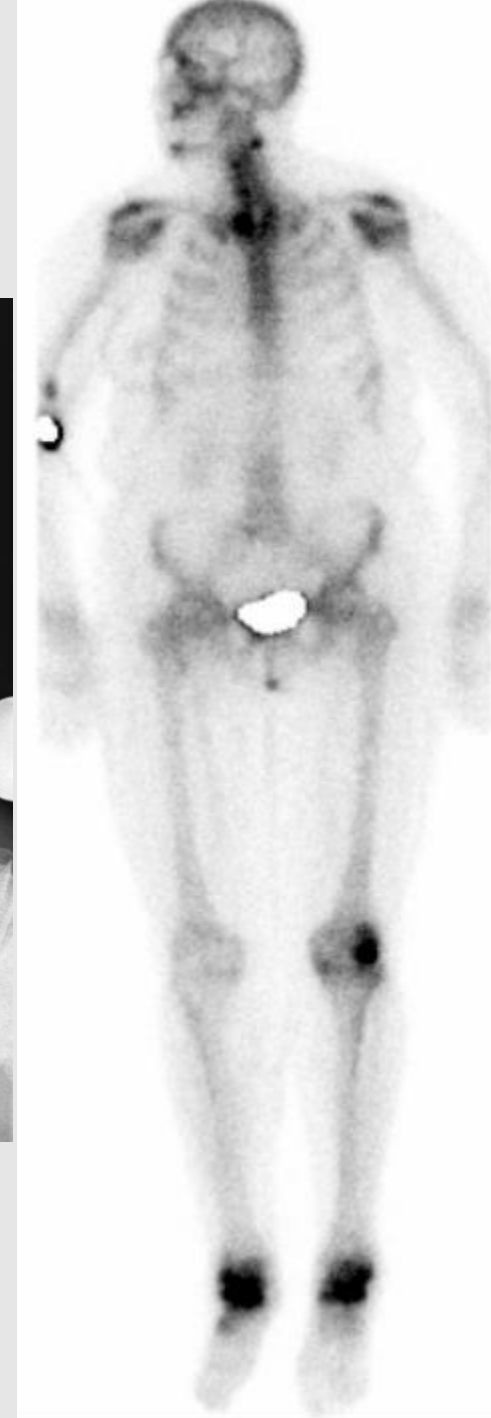

85 jaar
oud







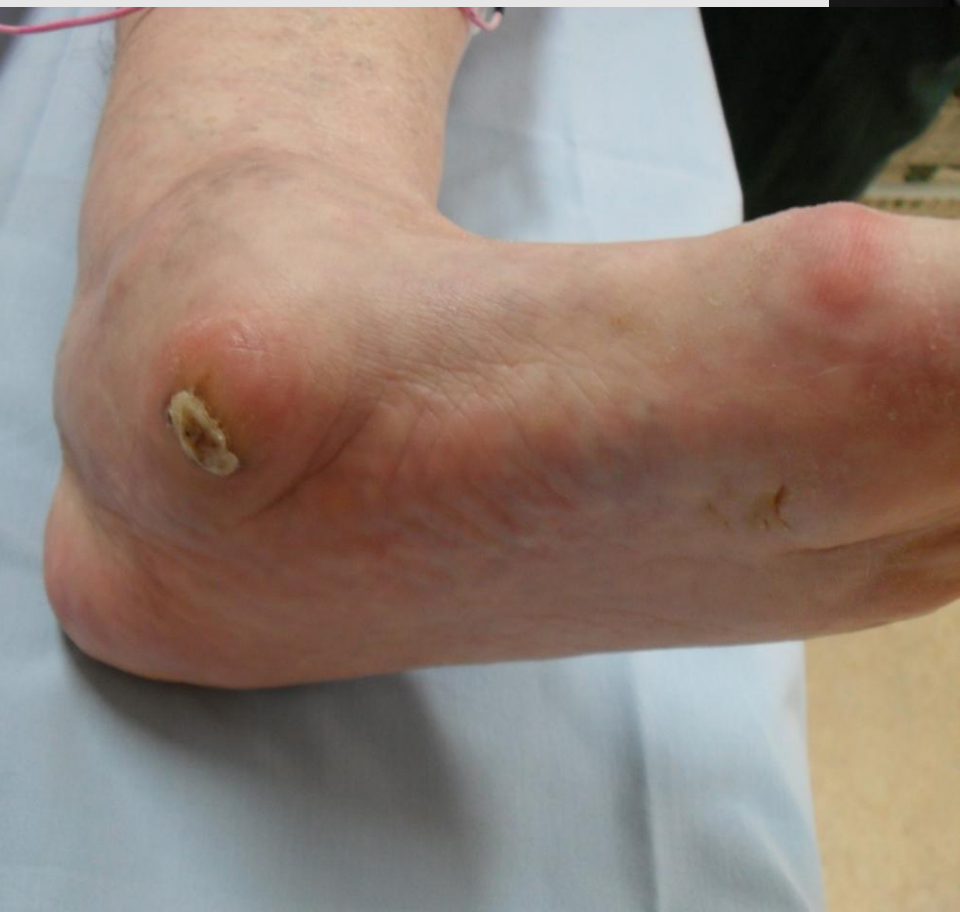

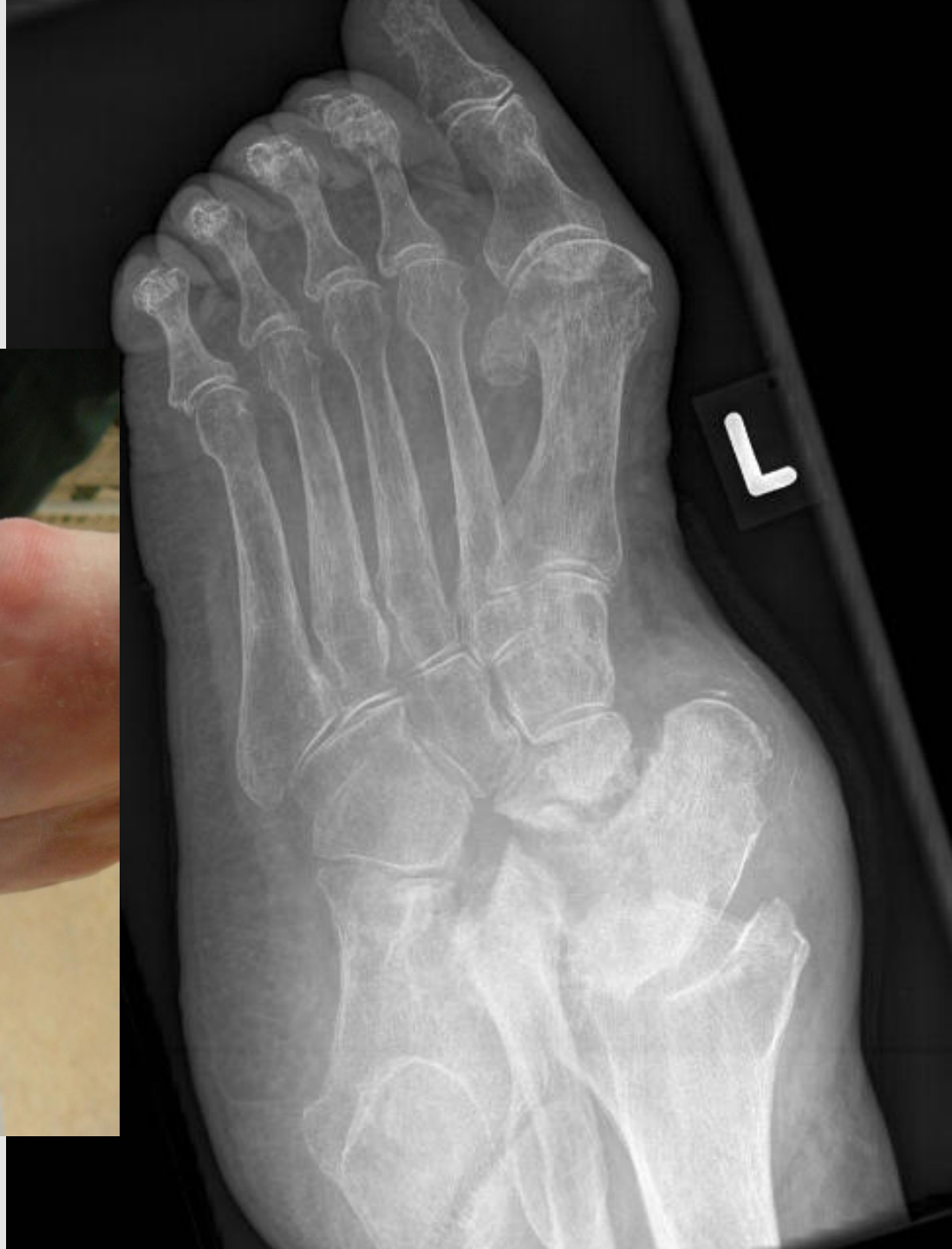

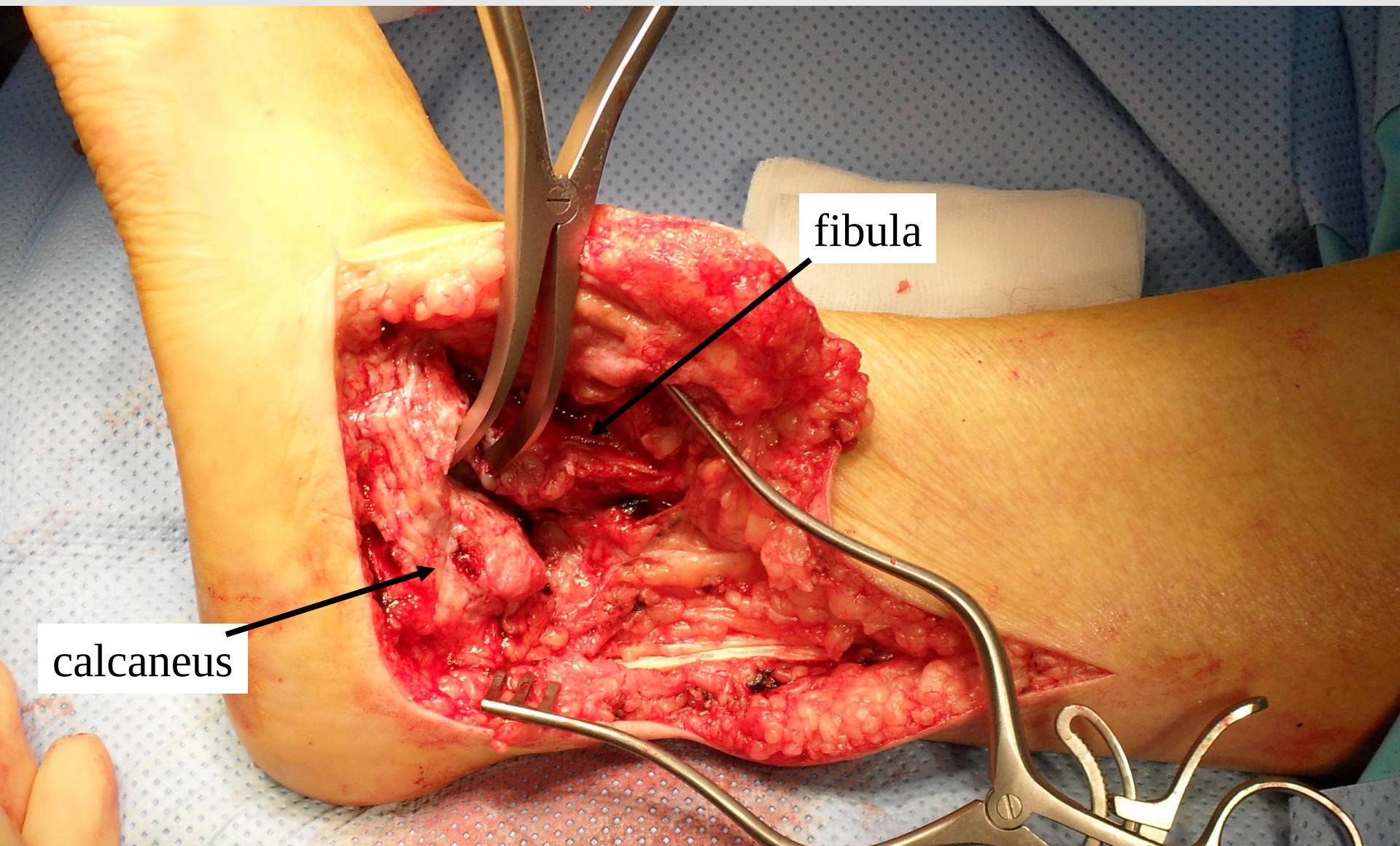

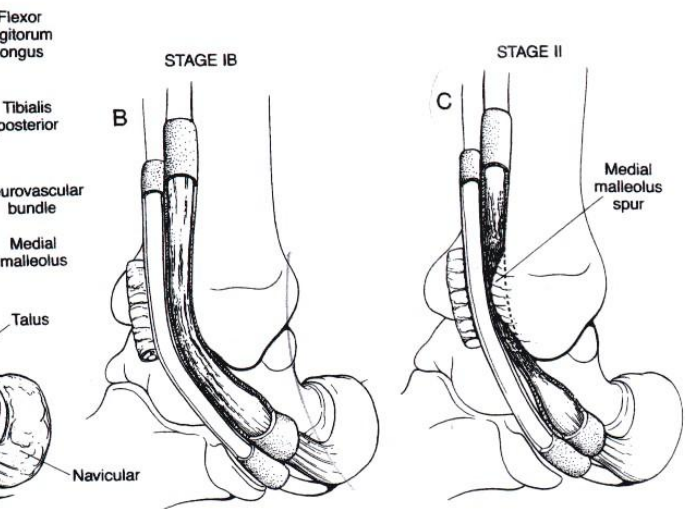

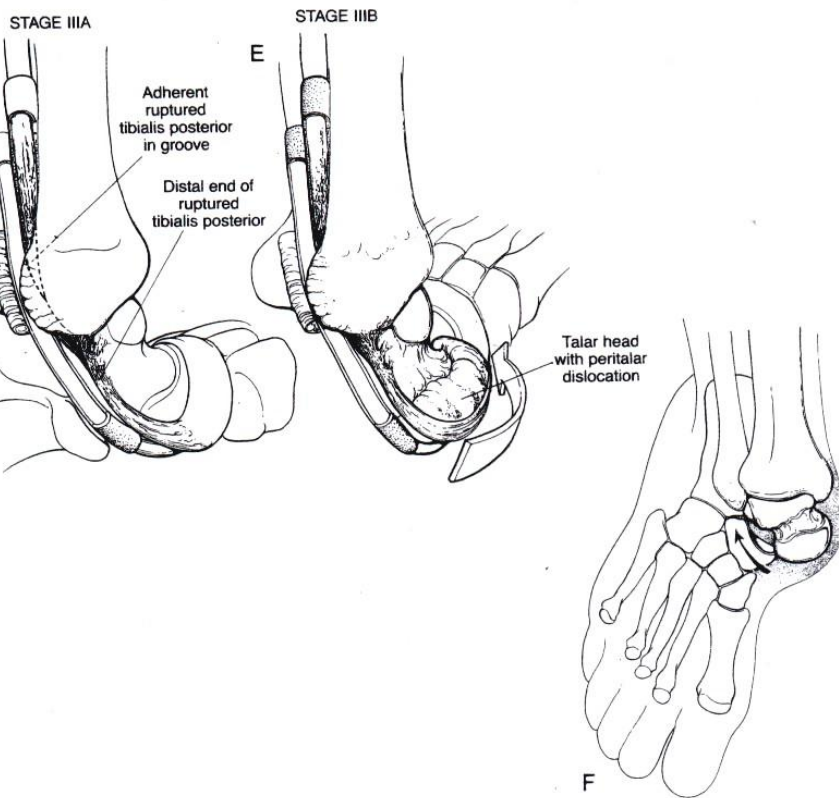

STAGE IIIB (AP X-RAY)



