

macroductyly of the foot

Lipofibromatous hamartoma

(macrodytrophia lipomatosa),

G.M. (M)
24-05-1964

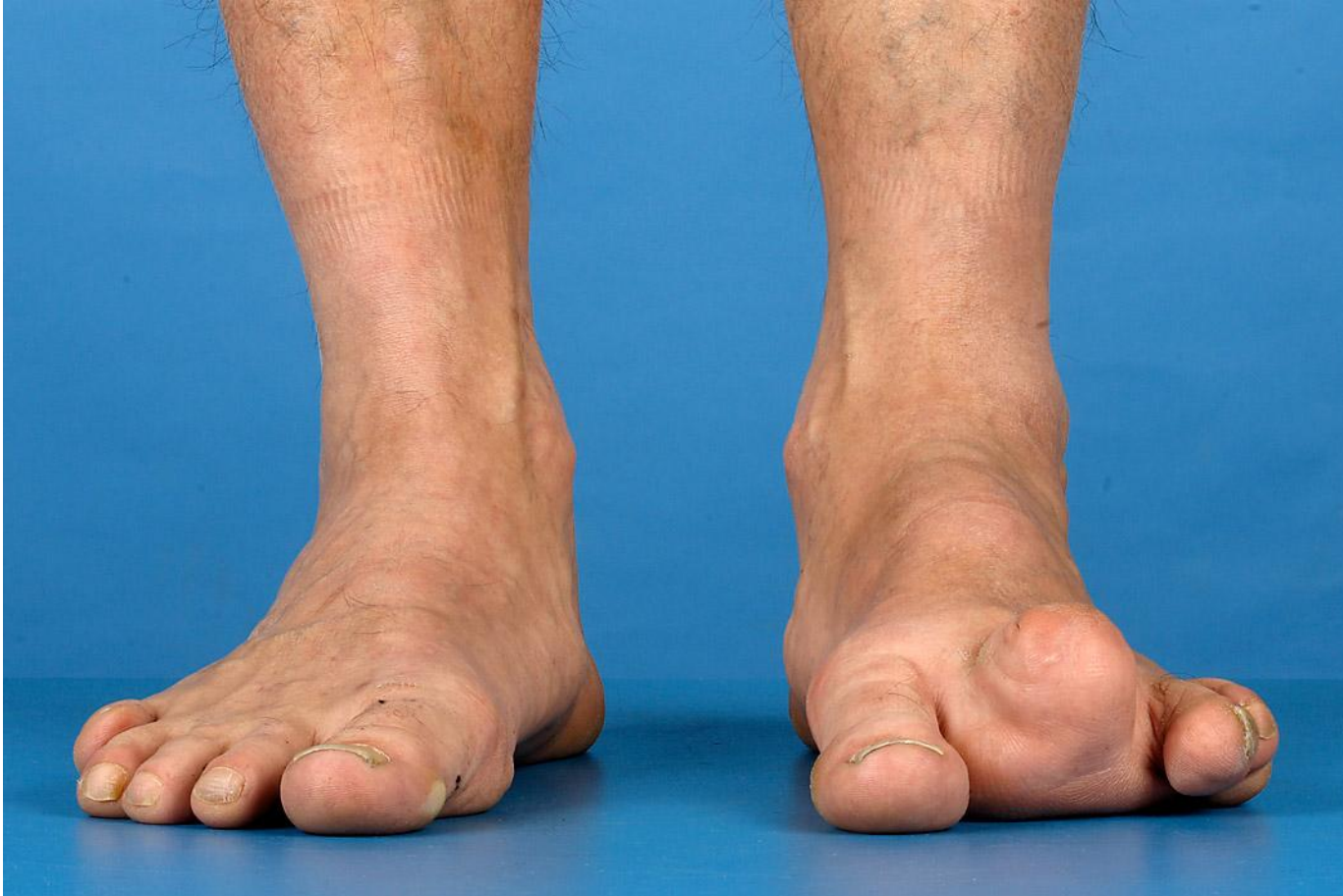

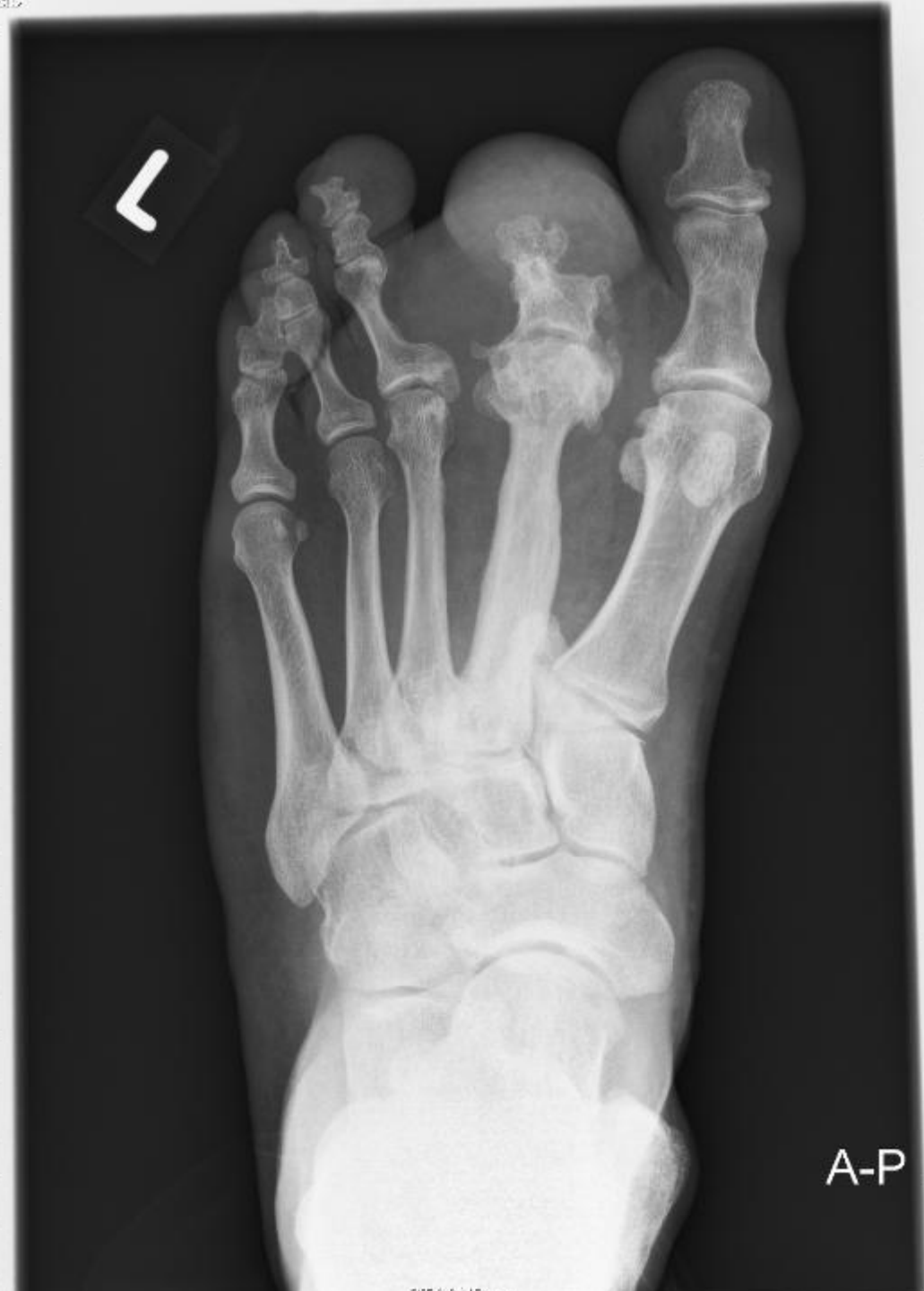

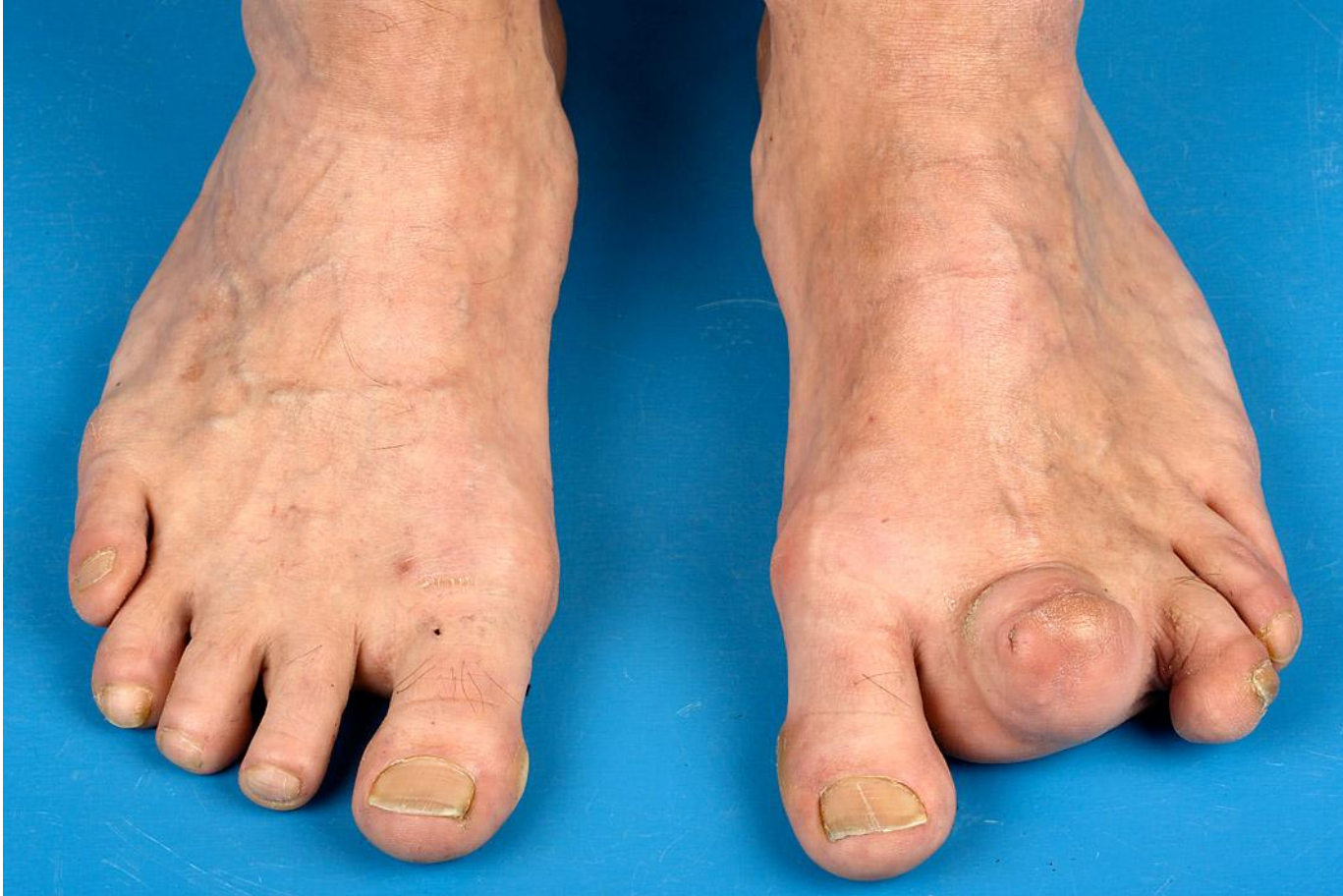

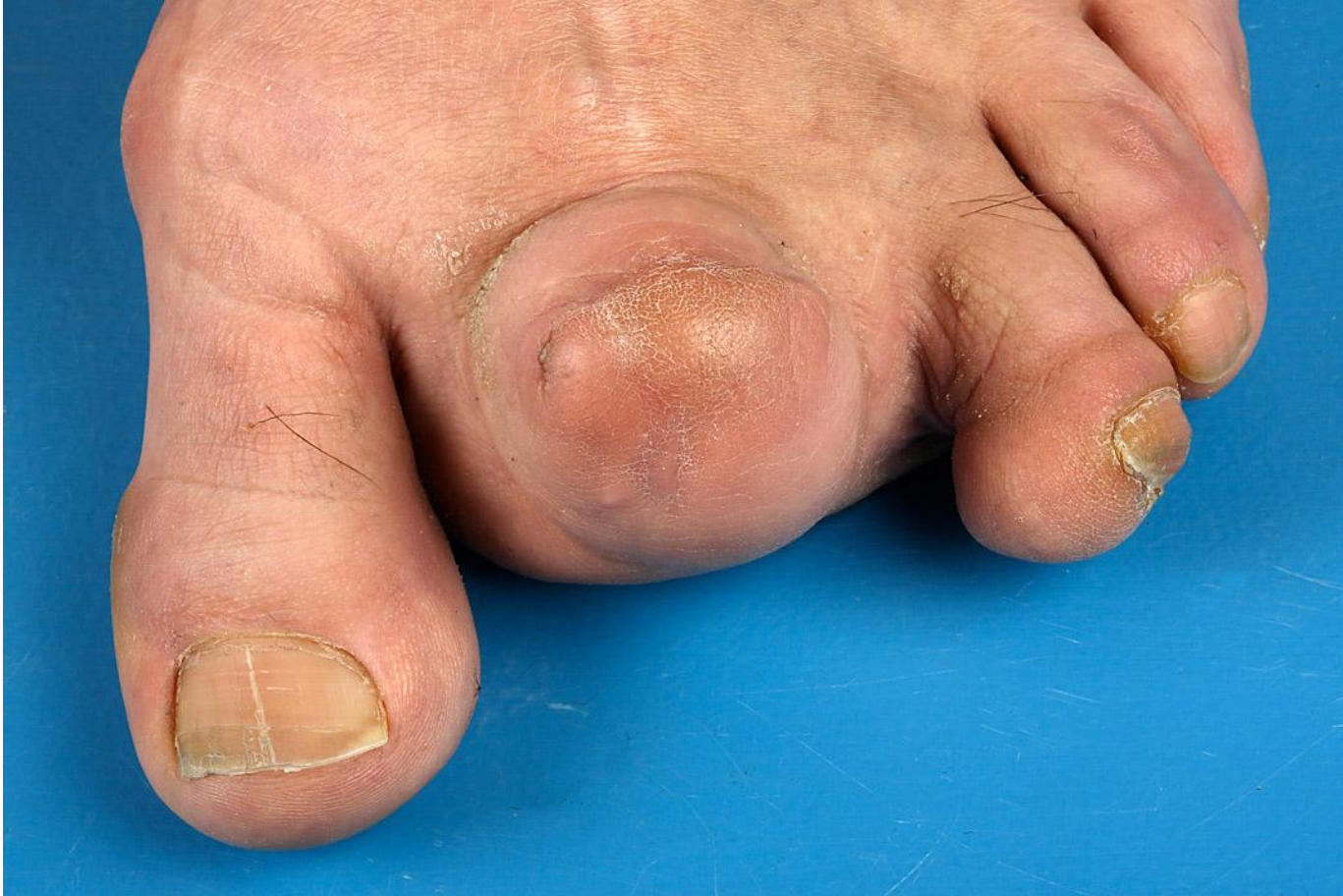

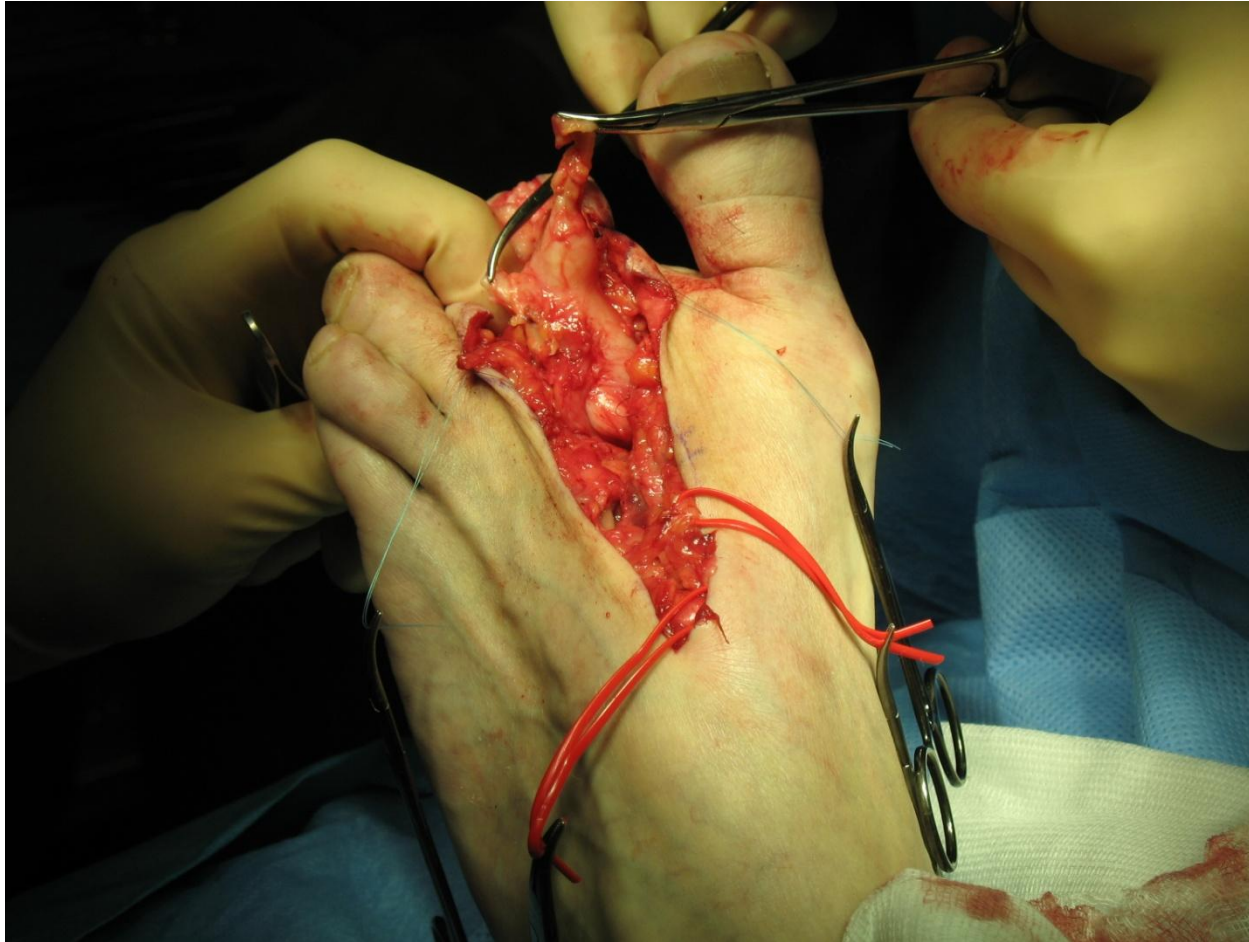

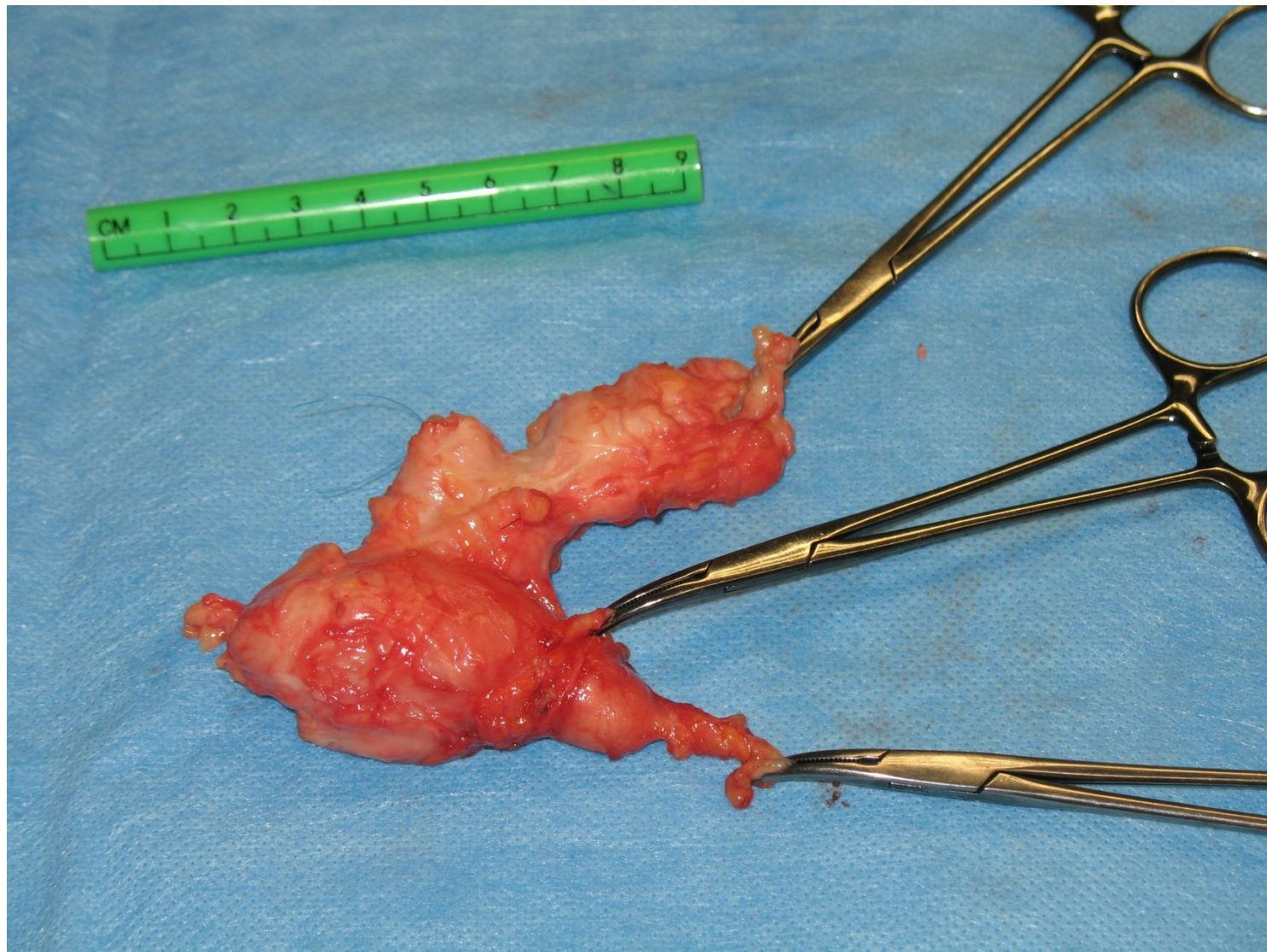

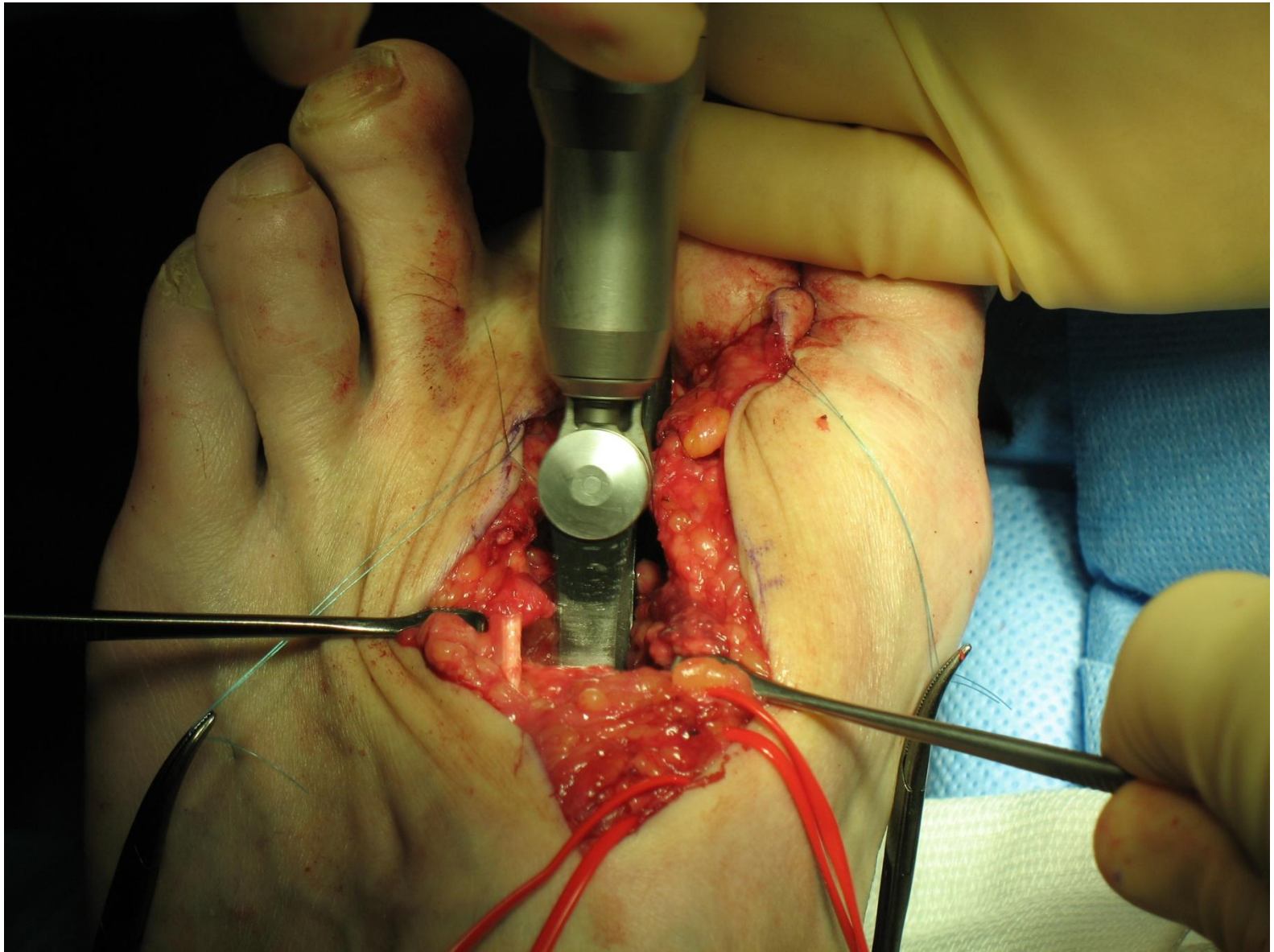

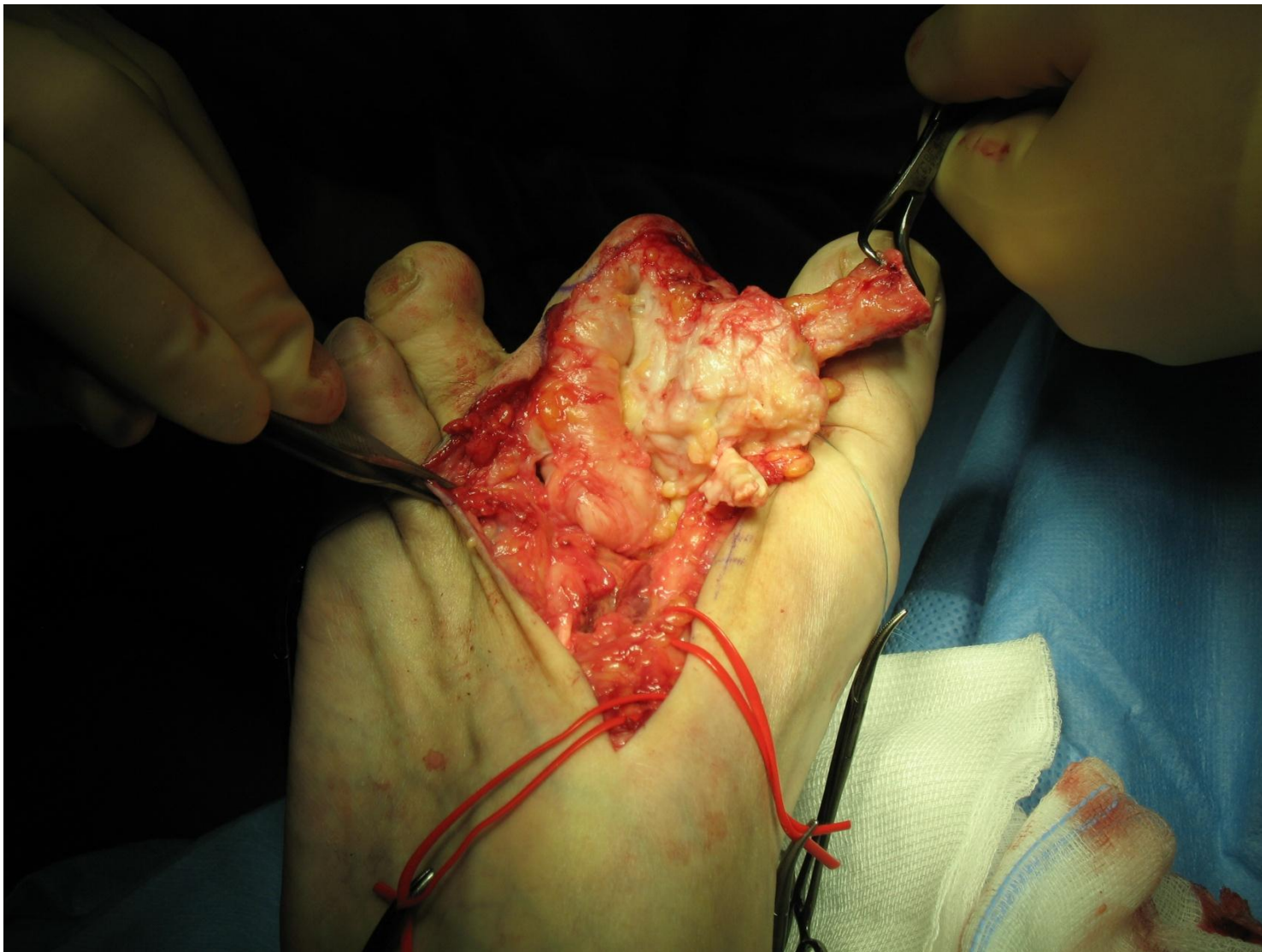

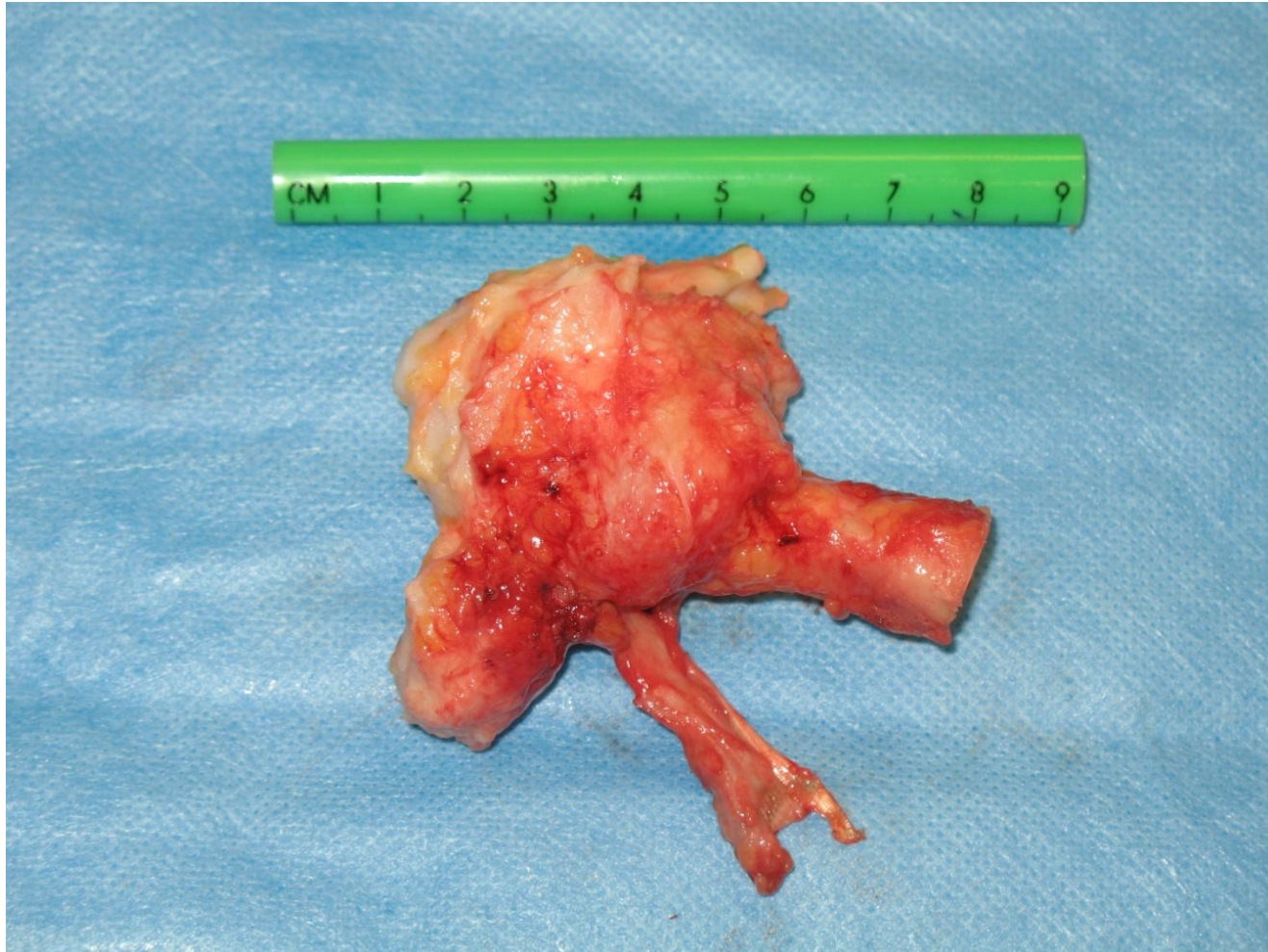

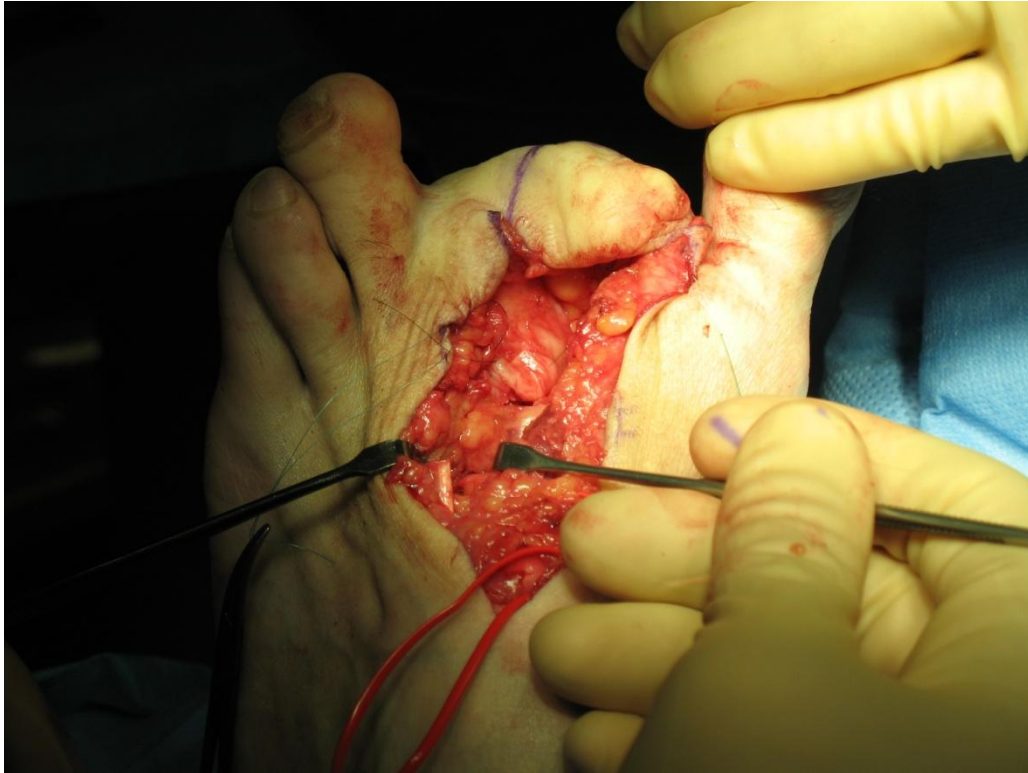

L.N. (V)

14-06-2008







